



Surya Dental Scan

(First floor)

Cell : 9842642007

Ph: 0462 - 2576700

Bharani Scans (OPP) ,

Near Murugan Kuruchi Signal , Tirunelveli -02

3D Maxillofacial Imaging Centre

Date :

Name of Patient : _____ Age : _____ Sex : _____

Referred by Dr. _____ Phone : _____

2D Imaging

- Standard - OPG
- Lateral Ceph
- Frontal Ceph
- P.N.S. or Water's View
- Lateral Skull
- Frontal Skull
- TMJ (open & Closed)
- Wrist Jiont
- Submentovertex
- A.P./ Towne's View
- Maxillary Sinus View

3D Imaging

- 3D Full Facial
- 3D Maxilla Single Arch
- 3D Mandible Single Arch
- 3D TMJ
- Implant Planing

Single Quadrant

| | |
|-----|-----|
| 1st | 2nd |
| 4th | 3rd |

Single Tooth

| | | | | | | | | | | | | | | | |
|---|---|---|---|---|---|---|---|---|---|---|---|---|---|---|---|
| 8 | 7 | 6 | 5 | 4 | 3 | 2 | 1 | 1 | 2 | 3 | 4 | 5 | 6 | 7 | 8 |
| 8 | 7 | 6 | 5 | 4 | 3 | 2 | 1 | 1 | 2 | 3 | 4 | 5 | 6 | 7 | 8 |

If anything else requied kindly specify :

Sign With Seal



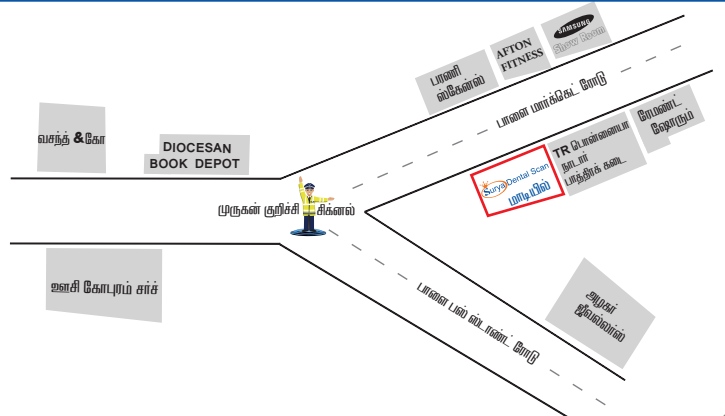

வேலை நேரம் : காலை 9.00 மணி முதல் இரவு 9.00 மணி வரை
ஞாயிறு உண்டு.